MR Images of Normal vs. OA

Patellar Cartilage



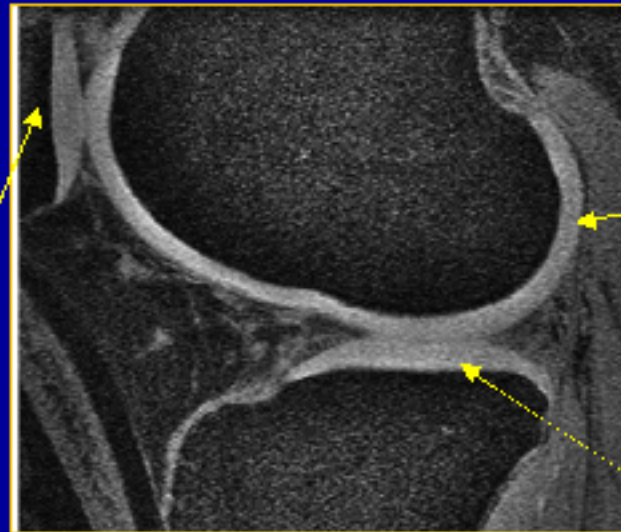

Femoral Cartilage

Tibial Cartilage

Healthy Volunteer



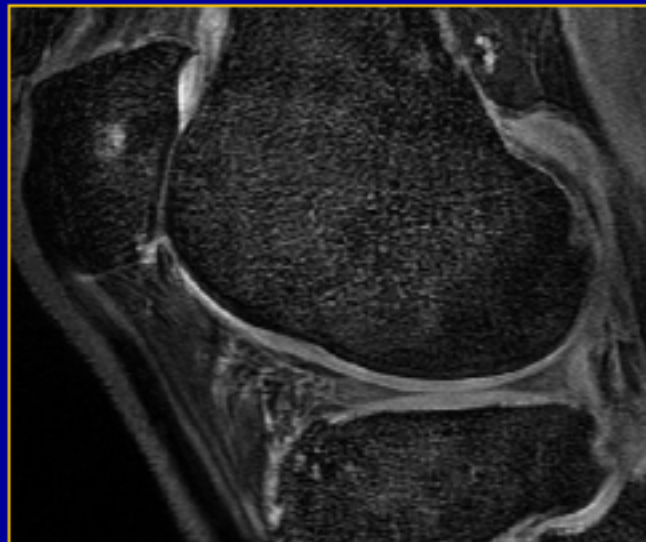

Mild OA



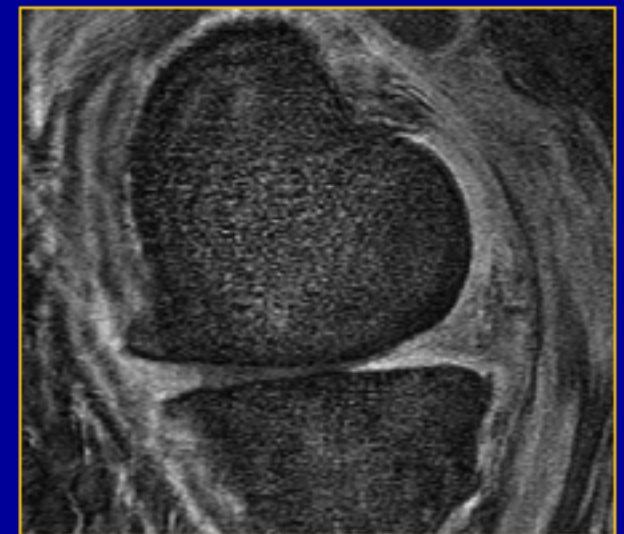

Severe OA